

## Collateral after Splenic Vein Thrombosis: Case Report

Martin H. Maurer<sup>1</sup> and Andrea De Gottardi<sup>2</sup>

<sup>1</sup>Department of Diagnostic and Interventional Radiology, University Medicine Oldenburg, University of Oldenburg  
Rahel-Straus-Str. 10, D-26133 Oldenburg, Germany

<sup>2</sup>Department of Gastroenterology and Hepatology, Cantonal Hospital Lucerne, Lucerne, Switzerland

Swiss Journal of Radiology and Nuclear Medicine - [www.sjoranjm.com](http://www.sjoranjm.com) - SJORANM GmbH - CH-3072 Ostermundigen bei Bern - Switzerland

**Keywords:** collaterals, splenic vein thrombosis, CT-angiography

<sup>1</sup>Corresponding author: [martin.maurer@uol.de](mailto:martin.maurer@uol.de) - received: 26.04.2024 - peer reviewed, accepted and published: 05.05.2024

### Report

A 46-year-old man presented to the emergency department because of relapsing abdominal pain in the left abdominal quadrants. At admission, he was in good general condition and his vital signs were normal. The only abnormal laboratory findings were a C-reactive protein of 30 mg/L and thrombocytes of 127 G/L. An abdominal computed tomography (CT) scan showed a thrombosis of the distal splenic vein (panel A, double arrow) with the presence of a superior and an inferior spleno-mesenteric collateral (panel A, asterisks). The axial CT scan (panel B, arrows) and Doppler sonography (panel C) showed that the thick



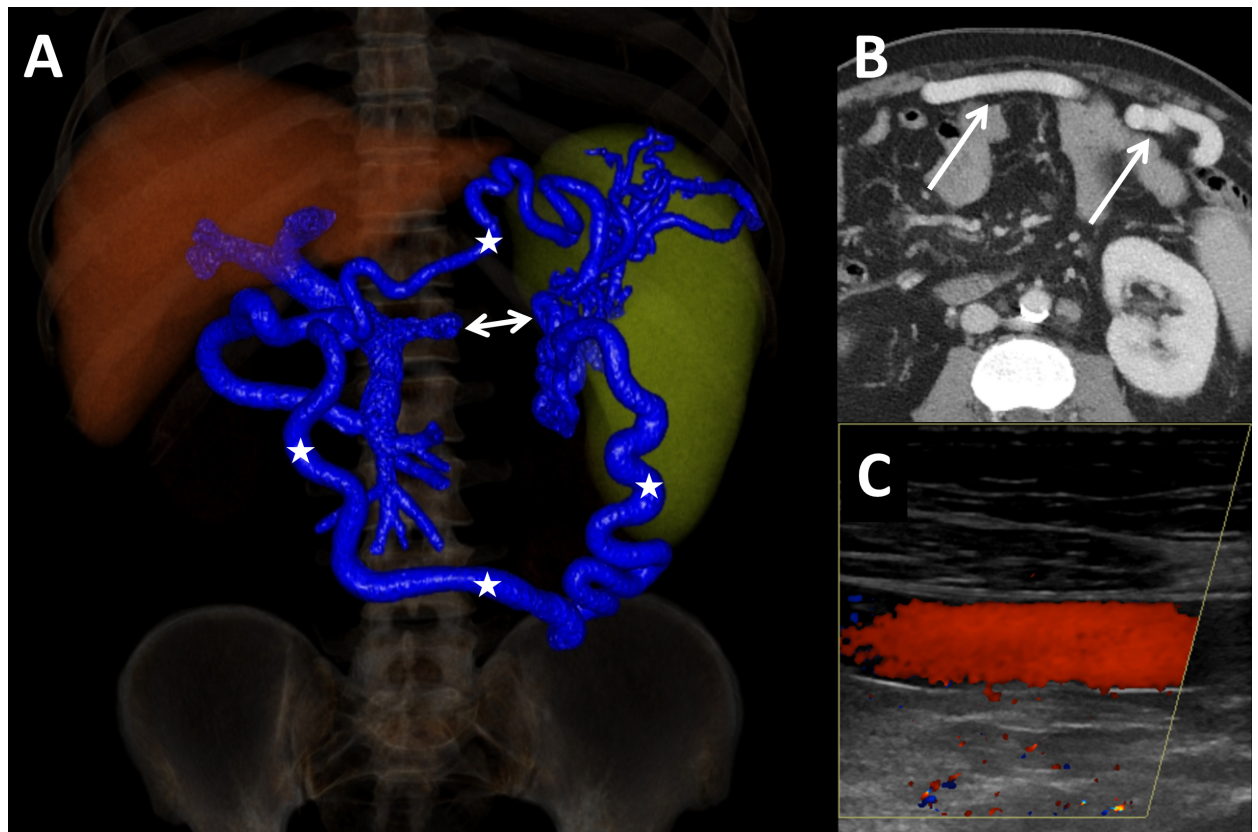

collaterals developed below the abdominal wall. A gastroscopy showed stage I fundic varices, but no esophageal varices. (1-10) This patient was diagnosed with a smoldering multiple myeloma 5 years earlier with regular follow-up in the hemato-oncology department. No other pro-thrombotic conditions were found and in a follow-up CT scan 6 months later the findings were un-changed despite anticoagulation.



*Splenic vein thrombosis is frequently diagnosed in the chronic stage, when collaterals have already developed (11-18).*

*In this case, the presence of two major spontaneous shunts between the splenic vein and the superior mesenteric vein is preventing complications (19-23) such as porto-systemic encephalopathy and variceal bleeding.*

Correspondence to:

Prof. Dr. med. Martin H. Maurer

Director of Department of Diagnostic and Interventional Radiology, University Medicine Oldenburg, University of Oldenburg, Rahel-Straus-Str. 10, 26133 Oldenburg, Germany, +49 441 403 72520, martin.maurer@uol.de



### Conflict of interest:

The authors declare that there were no conflicts of interest within the meaning of the recommendations of the International Committee of Medical Journal Editors when the article was written.

### Disclaimer/Publisher's Note:

The statements, opinions and data contained in all publications are solely those of the individual author(s) and contributor(s) and not of Swiss J. Radiol. Nucl. Med. and/or the editor(s). Swiss J. Radiol. Nucl. Med. and/or the editor(s) disclaim responsibility for any injury to people or property resulting from any ideas, methods, instructions or products referred to in the content.

### References

- 1 Vidal-Gonzalez J, Martinez J, Mulay A, et al. Evolution of spontaneous portosystemic shunts over time and following aetioloical intervention in patients with cirrhosis. JHEP Rep 2024;6(2):100977. DOI: <https://doi.org/10.1016/j.jhepr.2023.100977>.
- 2 Obmann VC, Ardoino M, Klaus J, et al. MRI Extracellular Volume Fraction in Liver Fibrosis-A Comparison of Different Time Points and Blood Pool Measurements. J Magn Reson Imaging 2024. DOI: <https://doi.org/10.1002/jmri.29259>.
- 3 Mansour N, Sirtl S, Angele MK, Wildgruber M. Management of Sinistral Portal Hypertension after Pancreatico-duodenectomy. Dig Dis 2024;42(2):178-185. DOI: <https://doi.org/10.1159/000535774>.
- 4 Karlsen TH, Rutter H, Carrieri P, et al. The EASL-Lancet Commission on liver health in Europe: prevention, case-finding, and early diagnosis to reduce liver-related mortality. Lancet 2024;403(10436):1522-1524. DOI: [https://doi.org/10.1016/S0140-6736\(24\)00204-6](https://doi.org/10.1016/S0140-6736(24)00204-6).
- 5 Ferraioli G, Barr RG, Berzigotti A, et al. WFUMB Guidelines/Guidance on Liver Multiparametric Ultrasound. Part 2: Guidance on Liver Fat Quantification. Ultrasound Med Biol 2024. DOI: <https://doi.org/10.1016/j.ultrasmedbio.2024.03.014>.
- 6 Dong Y, Wang WP, Zadeh ES, et al. Comments and illustrations of the WFUMB CEUS liver guidelines: Rare benign focal liver lesion, part I. Med Ultrason 2024;26(1):50-62. DOI: <https://doi.org/10.11152/mu-4260>.





7. Delgado MG, Mertineit N, Bosch J, Baumgartner I, Berzigotti A. Combination of Model for End-Stage Liver Disease (MELD) and Sarcopenia predicts mortality after transjugular intrahepatic portosystemic shunt (TIPS). *Dig Liver Dis* 2024. DOI: <https://doi.org/10.1016/j.dld.2024.03.003>.
8. Zbinden L, Catucci D, Suter Y, et al. Automated liver segmental volume ratio quantification on non-contrast T1-Vibe Dixon liver MRI using deep learning. *Eur J Radiol* 2023;167:111047. DOI: <https://doi.org/10.1016/j.ejrad.2023.111047>.
9. Vikhe VB, Khandol D, Garud AA. A Young Male With Non-cirrhotic Cryptogenic Portal Cavernoma: An Authoritative Case Study. *Cureus* 2023;15(12):e50570. DOI: <https://doi.org/10.7759/cureus.50570>.
10. Tang R, Wu G, Yu Q, et al. Location and extent of cavernous transformation of the portal vein dictates different visceral side revascularization in Meso-Rex bypass. *BMC Surg* 2023;23(1):276. DOI: <https://doi.org/10.1186/s12893-023-02168-3>.
11. Felli E, Selicean S, Guixe-Muntet S, et al. Mechanobiology of portal hypertension. *JHEP Rep* 2023;5(11):100869. DOI: <https://doi.org/10.1016/j.jhepr.2023.100869>.
12. Cathomas M, Mueller F, Mertineit N, et al. Comparison of transarterial bland embolization and drug-eluting beads transarterial chemoembolization for very early and early hepatocellular carcinoma not amenable for surgery or ablation: a single center retrospective data analysis. *J Gastrointest Oncol* 2023;14(5):2167-2177. DOI: <https://doi.org/10.21037/jgo-23-261>.
13. Zhao JW, Cui XH, Zhao WY, et al. Acute mesenteric ischemia secondary to oral contraceptive-induced portomesenteric and splenic vein thrombosis: A case report. *World J Clin Cases* 2022;10(29):10629-10637. DOI: <https://doi.org/10.12998/wjcc.v10.i29.10629>.
14. Renzulli M, Dajti E, Ierardi AM, et al. Validation of a standardized CT protocol for the evaluation of varices and porto-systemic shunts in cirrhotic patients. *Eur J Radiol* 2022;147:110010. DOI: <https://doi.org/10.1016/j.ejrad.2021.110010>.
15. Nery F, Carneiro P, Correia S, et al. Systemic inflammation as a risk factor for portal vein thrombosis in cirrhosis: a prospective longitudinal study. *Eur J Gastroenterol Hepatol* 2021;33(1S Suppl 1):e108-e113. DOI: <https://doi.org/10.1097/MEG.0000000000001982>.
16. Chen BB, Mu PY, Lu JT, et al. Sinistral portal hypertension associated with pancreatic pseudocysts - ultrasonography findings: A case report. *World J Clin Cases* 2021;9(2):463-468. DOI: <https://doi.org/10.12998/wjcc.v9.i2.463>.
17. Rana SS, Sharma R, Ahmed SU, Gupta R. Endoscopic ultrasound-guided transmural drainage of walled-off pancreatic necrosis in patients with portal hypertension and intra-abdominal collaterals. *Indian J Gastroenterol* 2017;36(5):400-404. DOI: <https://doi.org/10.1007/s12664-017-0792-y>.
18. Arslan S, Onur MR, Akpınar E. A rare cause of upper gastrointestinal hemorrhage: chronic thrombosis of the splenic artery. *Turk J Gastroenterol* 2017;28(3):221-222. DOI: <https://doi.org/10.5152/tjg.2017.16745>.
19. Sule A, Borja A, Chin TJ. Progression of Thrombus in Portal Vein, Superior Mesenteric Vein, and Splenic Vein Even on Anticoagulation in a Patient with Ascending Colonic Malignancy with Liver Metastasis: Portal Vein Thrombosis versus Portal Vein Tumor Thrombosis. *Int J Angiol* 2016;25(5):e97-e99. DOI: <https://doi.org/10.1055/s-0034-1544125>.
20. McIntyre B, Marsh M, Walden J. Puzzles in practice: splenic vein thrombosis. *Postgrad Med* 2016;128(5):538-40. DOI: <https://doi.org/10.1080/00325481.2016.1185922>.
21. Novelli PM, Cho K, Rubin JM. Sonographic assessment of spleen stiffness before and after transjugular intrahepatic portosystemic shunt placement with or without concurrent embolization of portal systemic collateral veins in patients with cirrhosis and portal hypertension: a feasibility study. *J Ultrasound Med* 2015;34(3):443-9. DOI: <https://doi.org/10.7863/ultra.34.3.443>.
22. Tang J, Abbas J, Hoetzel K, et al. Ligation of superior mesenteric vein and portal to splenic vein anastomosis after superior mesenteric-portal vein confluence resection during pancreaticoduodenectomy - Case report. *Ann Med Surg (Lond)* 2014;3(4):137-40. DOI: <https://doi.org/10.1016/j.amsu.2014.08.001>.
23. Dragoteanu M, Balea IA, Piglesan CD. Nuclear medicine dynamic investigations in the diagnosis of Budd-Chiari syndrome. *World J Hepatol* 2014;6(4):251-62. DOI: <https://doi.org/10.4254/wjh.v6.i4.251>.